

DIAGNOSTIC MICROBIOLOGY

Libuše Kolářová
Václava Adámková

Institute for Immunology and Microbiology,
1st. Fac.Med., Charles Univ. in Prague Czech Republic

Which factors should precipitate testing?

- CLINICAL SYMPTOMS
- CONTACT WITH INFECTED INDIVIDUALS
- TRAVEL HISTORY
- IMMUNE STATUS OF THE PATIENT (e.g. compromised patient -increase in the number of patients whose immune systems are compromised through underlying illness, chemotherapy, transplantation)
- DOCUMENTED PREVIOUS INFECTION
- SCREENING (e.g., outbreak situation)

How determine causative agent of the disease?

- **DIRECT OR INDIRECT METHODS**

- **Direct methods** (e.g, microscopy, cultivation of specific nucleid acids, detection of specific antigens) = highly specific and unambigously recommendable, however, in some cases: either low sensitivity (microscopy) or expensive, but important - the possibility of testing the sensitivity to ATB.
- **Indirect methods** (e.g. serological methods = sometimes can be of low sensitivity and specificity)

How determine causative agent of the disease?

- Examination of exact sample (dependence on clinical symptoms and signs!!!) isolated:
 - from exact site;
 - at the exact time interval;
 - transport to laboratory examination under adequate conditions (standards)
 - examined by adequate methods (standards)

MATERIAL

Clinical symptoms = specific material in which the
causative agent can be detected
= isolation at exact time

e.g.,

stool

urine

blood

cerebrospinal fluid

sputum

organ biopsies, aspirates

smears, etc.



Body site	Specimen (examples)	Test options (examples)
Blood	whole blood, serum, anticoagulated blood, etc.	culture, QBC microhematocrit centrifugation, Buffy coat films, Knott concentration, membrane filtr. techniq. immunoassays, animal inoculation
Bone marrow	aspirate	culture, histopathology, thick and thin smears, PCR
CNS	spinal fluid, brain biopsy specimen	culture, wet examination, stained smears, immunoassays, PCR
Eye	aspirates from below surface, biopsy specimen	culture, wet preparation, stained smears,
Skin	smears, scrapings, aspirates from below surface, biopsy specimen	culture, histopathologic testing, squash preps (stained smears),
Intestinal tract	fresh stool	culture, direct wet smear, concentr., permanent stained smear, ag. det.
	anal smear	culture, direct wet smear
	preserved stool	concentration, permanent stained smear
	sigmoidoscopy material	direct wet smear, stained smear
	duodenal contents	
	anal impression smear	exam. of tapes for pinworm eggs
Liver and spleen	sputum, induced sputum, bronchoalveolar lavage fluid, transbronchial aspirate, brush biopsy specimen, aspirate, open-lung biopsy specimen	wet preparation, stained smear, immunoassays, histopathologic testing, PCR
Lymph node	biopsy specimen	culture, stained smear, histopathol. test., PCR
Muscle	biopsy specimen	histopathologic testing, PCR
Urogenital system	vaginal discharge, urethral discharge, prostatic secretions, urine, biopsy specimen	culture, wet preparation, stain. smears, histopathol. test.

DETECTION OF THE AGENT

1) DIRECT – macroscopically or microscopically

- **culture:** predetermined culture media or tissue cultures under controlled laboratory conditions
- **non-concentration methods:** native fresh mounts
stained smears
- **concentration methods:** flotation
sedimentation
filtration
- **specific methods:** detection of DNA, circulating antigens

Detection of the parasite DNA: limited use

Material: e.g. incompressible blood, stool, urine
(fresh, frozen, fixed in pure **100% alcohol**)



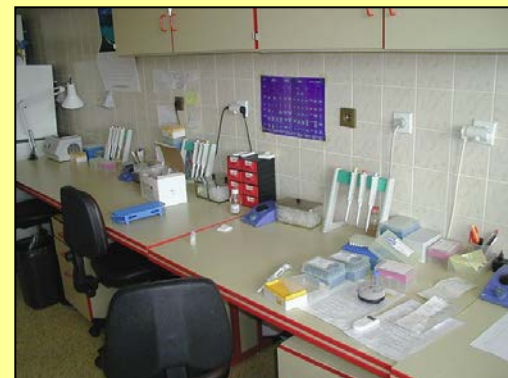

MACROSCOPICAL examination of samples



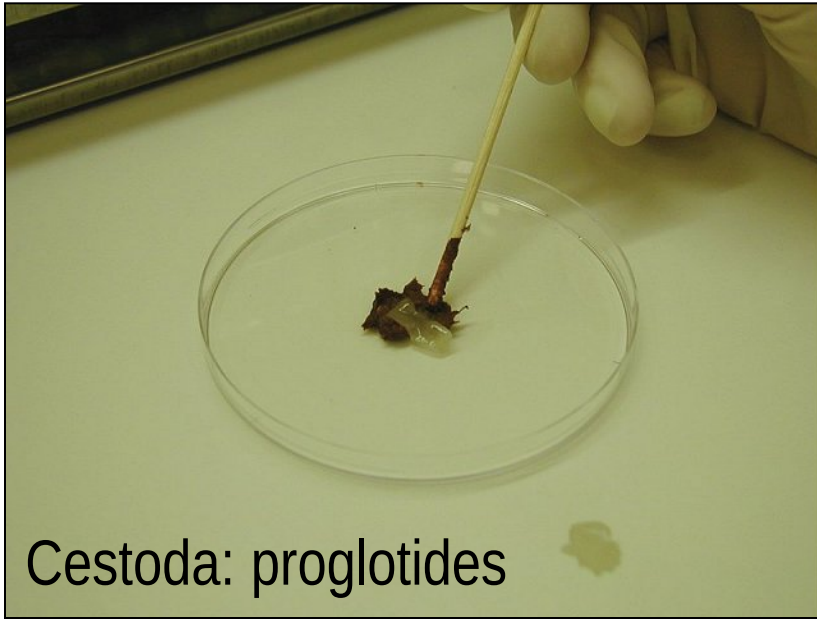

Cestoda: proglotides



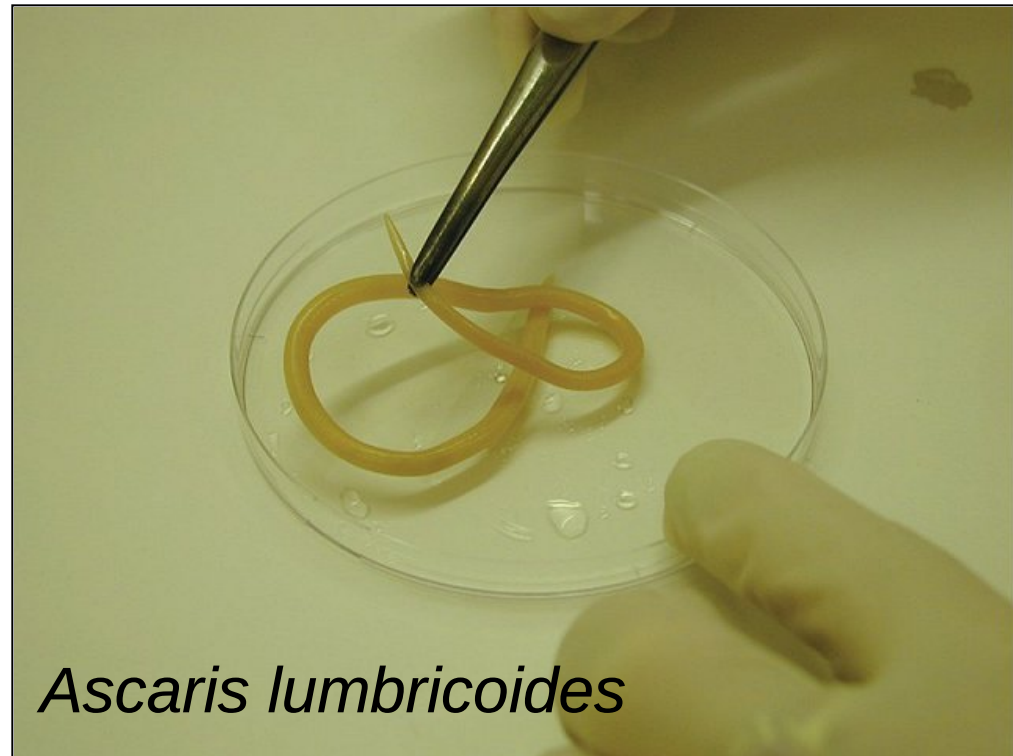

Ascaris lumbricoides

CULTURE



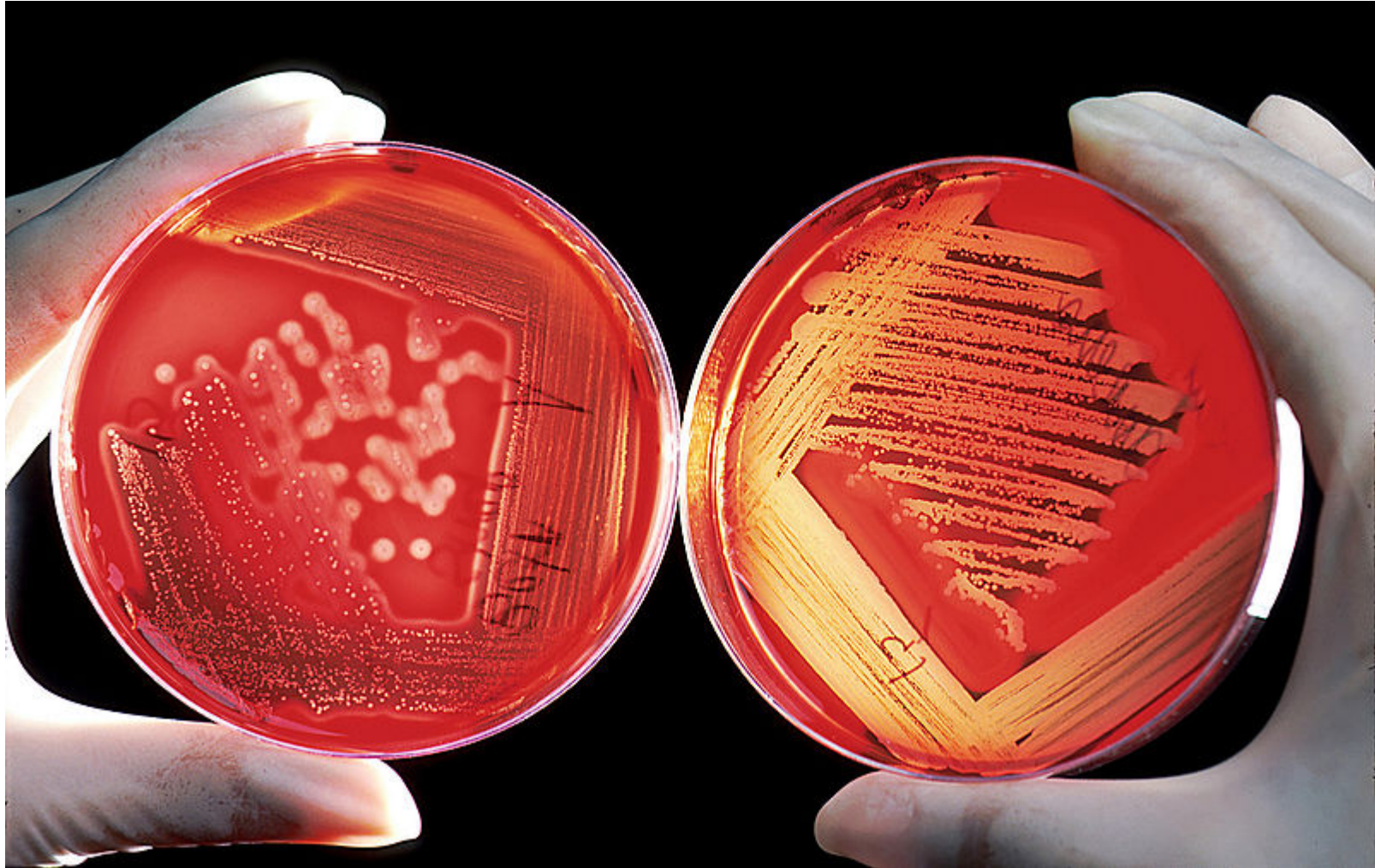

BLOOD CULTURE

Very important - e.g., due to sepsis, pneumonia, fever of unknown origin, puerperal sepsis, pelvic inflammation, neonatal epiglottitis...



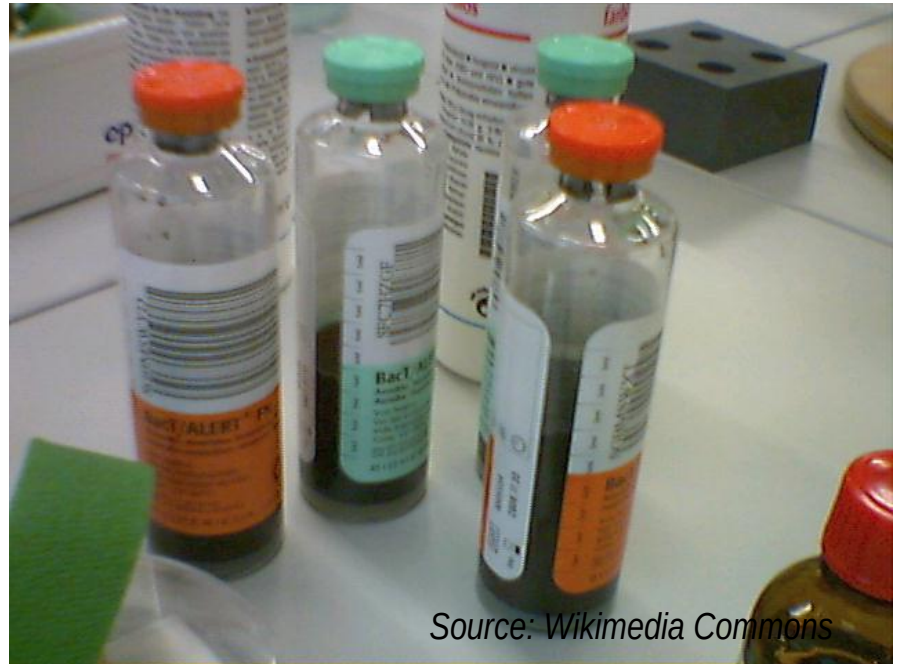

Source: Wikimedia Commons

Principles for Collection

- Gloves will be worn in accordance with standard precautions.
- A physician's order must be obtained for specimen collection.
- Appropriate verification of the patient's identity, by means of an armband or area specific procedure, will occur before the specimen collection.
- Cultures should be drawn before administration of antibiotics, if possible.
- If at all possible, blood cultures should not be drawn from lines, but should be drawn via venipuncture.

Materials

- Chlorhexidine swabs (1-2 packages)
- Alcohol swabs
- Blood culture bottles (2 bottles per set)
- 2 syringes (adult: 20 cc, pediatric: 5 cc)
- 2 needles (adult: 22 gauge or preferably larger butterfly or standard needle; pediatric: 25 or 23 gauge butterfly or standard needle)
- Gloves (sterile & nonsterile)
- Tourniquet
- Sterile gauze pad
- Adhesive strip or tape
- Self-sticking patient labels
- Plastic zip lock specimen bags



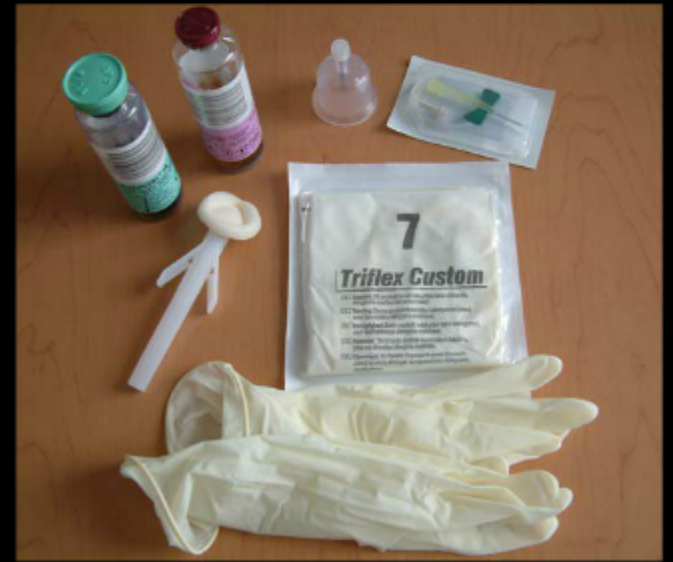

Step 7 – Draw Blood

7. Draw blood. Note the appropriate volume to obtain:

	Syringe needed	Aerobic bottle	Anaerobic bottle
Adult	20 ml	10 ml	10 ml
Pediatric	20 ml	2.5 - 10 ml	2.5 - 10 ml
Infant	3 ml	0.5 -1 ml	0.5-1 ml
Adult (low volume)*		All	None

Do not overfill bottles (do not add more than 10 ml of blood to each bottle)

*In some cases, it may not be possible to obtain 20 ml blood from an adult. If 10 ml or less is obtained, place all of the blood in the aerobic bottle.



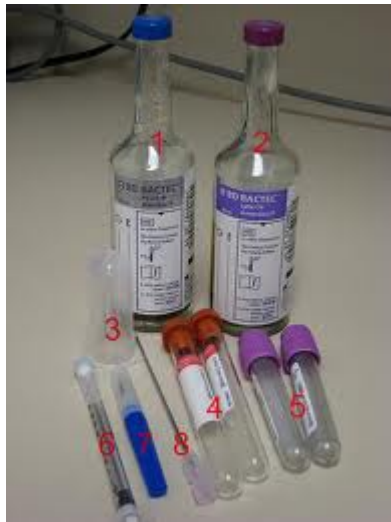

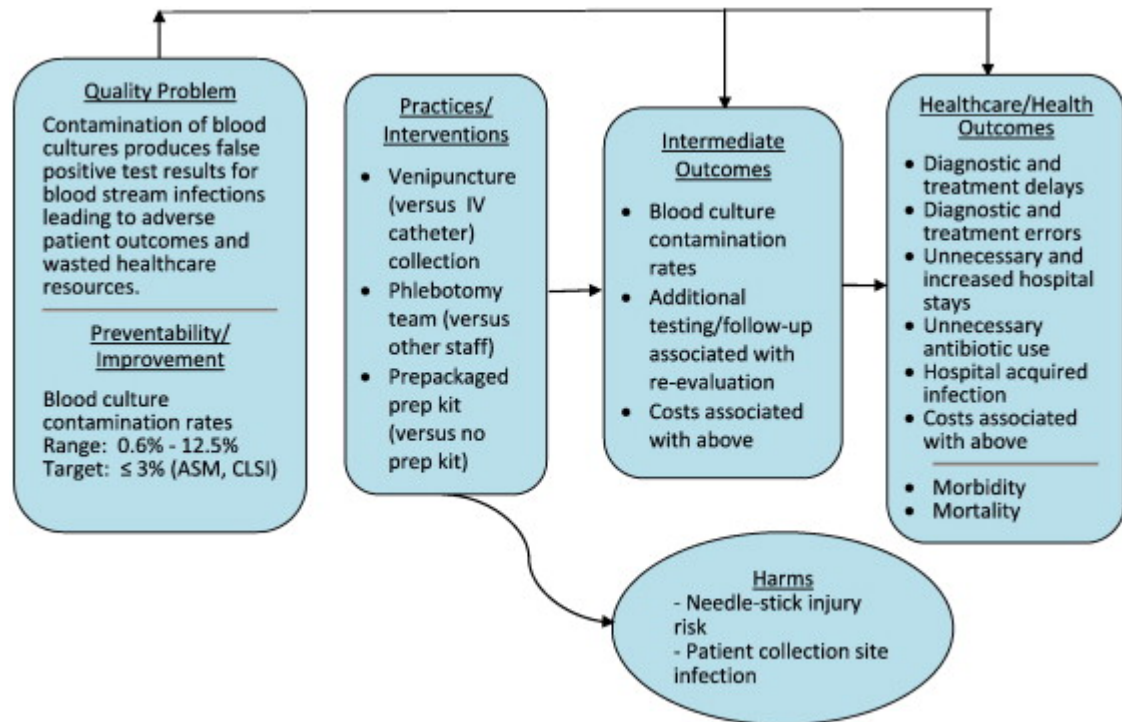

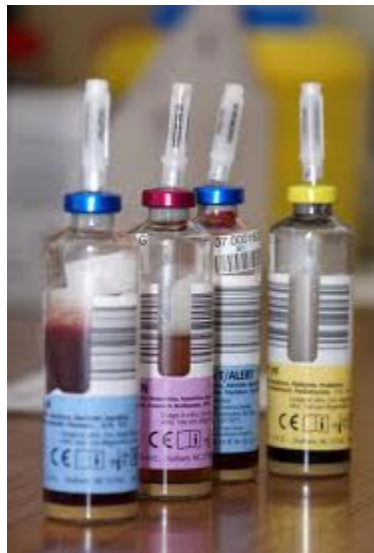

CEREBROSPINAL FLUID CULTURE

+ other normally sterile fluids – e.g., peritoneal, pleural, synovial

1-3 ml of fluid transported to the laboratory
as soon soon as possible



Source: Wikimedia Commons

DEFINITION OF SIGNIFICANT BACTERIURIA IN PREGNANCY

- in an asymptomatic pregnant woman, bacteriuria is considered significant if two consecutive voided urine specimens grow $> 10^5$ cfu/mL of the same bacterial species on quantitative culture; or a single catheterised specimen grows $> 10^5$ cfu/mL of a uropathogen
- in a pregnant woman with symptoms compatible with UTI, bacteriuria is considered significant if a voided or catheterised urine specimen grows $> 10^3$ cfu/mL of a uropathogen

- $> 10^3$ cfu/mL of uropathogens in a mid-stream sample of urine (MSU) in acute uncomplicated cystitis in women
- $> 10^4$ cfu/mL of uropathogens in an MSU in acute uncomplicated pyelonephritis in women.
- $> 10^5$ cfu/mL of uropathogens in an MSU in women, or $> 10^4$ cfu/mL uropathogens in an MSU in men,
- or in straight catheter urine in women, in a complicated UTI.

**In a suprapubic bladder puncture specimen,
any count of bacteria is relevant.**

Escherichia coli – 10^8 / ml

ASYMPTOMATIC BACTERIURIA

- diagnosed if two cultures of the same bacterial strain (in most cases the species only is available), taken > 24 h apart, show bacteriuria of > 10^5 cfu/mL of uropathogens

MICROSCOPICAL examination of samples



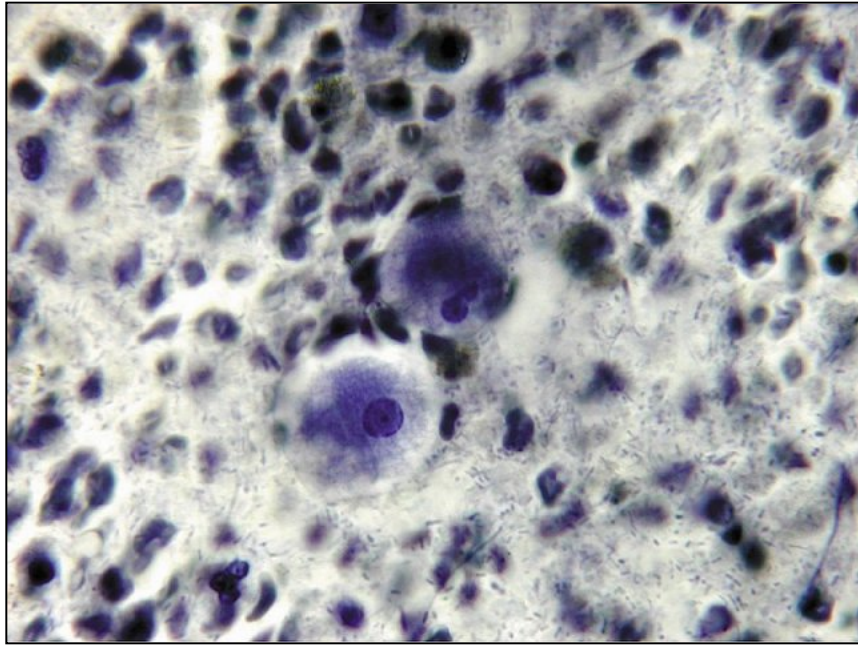

Entamoeba histolytica cysts



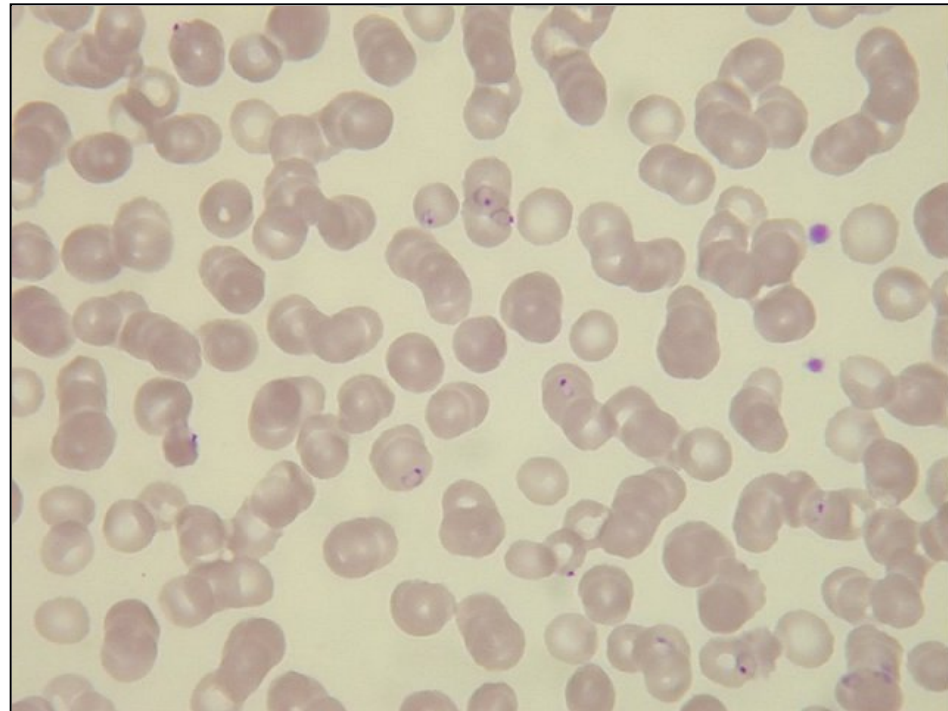

Plasmodium falciparum

CULTURE & MICROSCOPY

Material: **Smears**

e.g., of vaginal mucosa *Trichomonas vaginalis*

1. MICROSCOPY

EXAMINATION of smear - *in vivo*, staining by Giemsa - MOP)



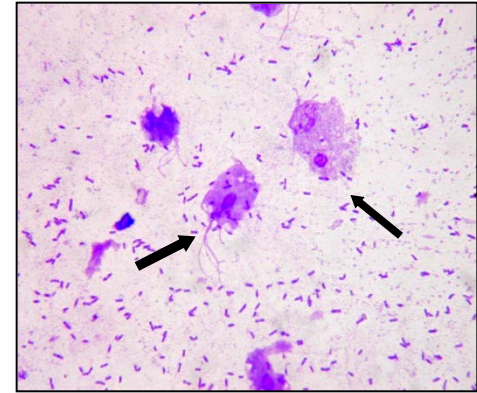

2. CULTURE → MIKROSCOPY



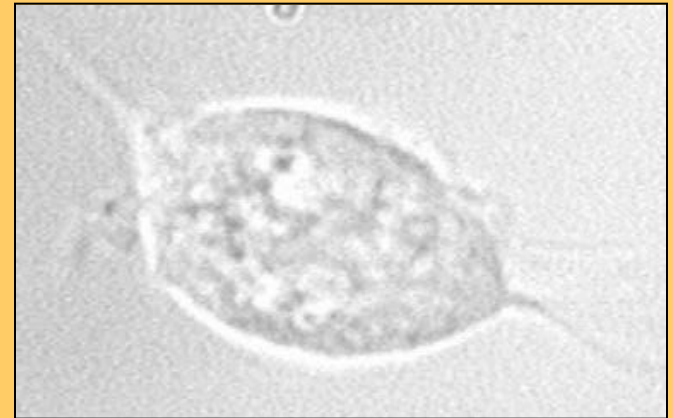

MICROSCOPY

NATIVE WET MOUNTS



Enterobius vermicularis

MICROSCOPY

WET FRESH STAINED MOUNT



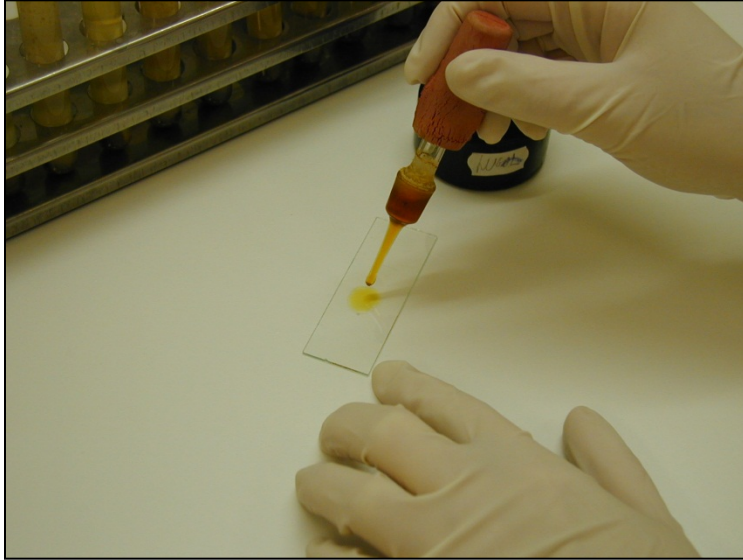

Staining e.g. by **Lugol's iodine** (e.g., amoebae)



MICROSCOPY

WET FRESH MOUNTS OF ORGAN BIOPSIES

*Quantitative compressed biopsy technique
(QCTB)*

e.g. *Schistosoma* eggs



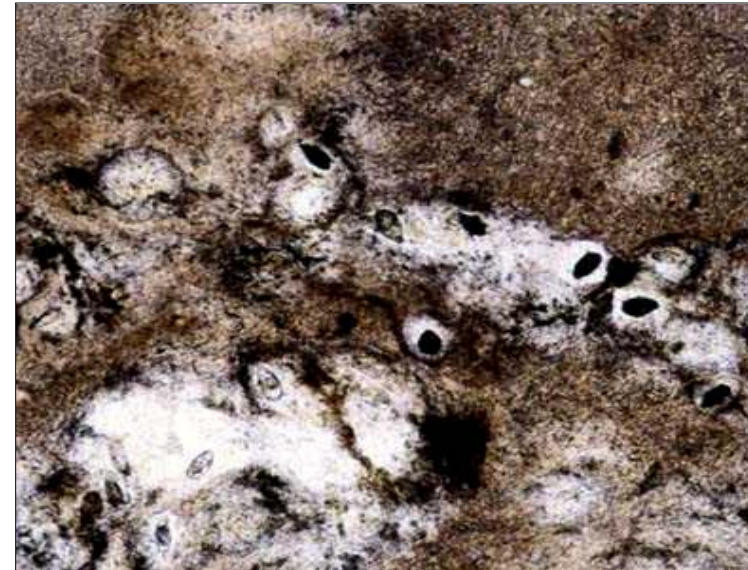

MICROSCOPY

STAINED DRY SMEARS



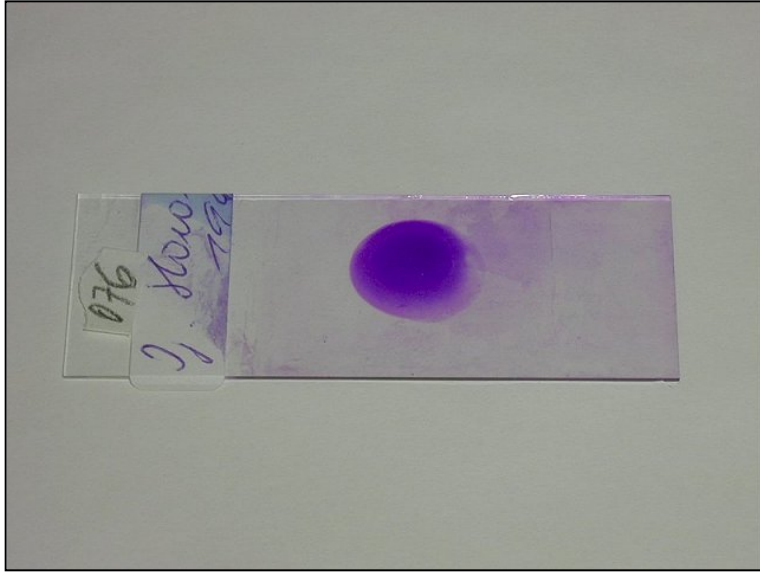

Thick smear stained by Giemsa
(no fixation by methanol)

e.g. blood: malaria, filariases
material: peripheral blood

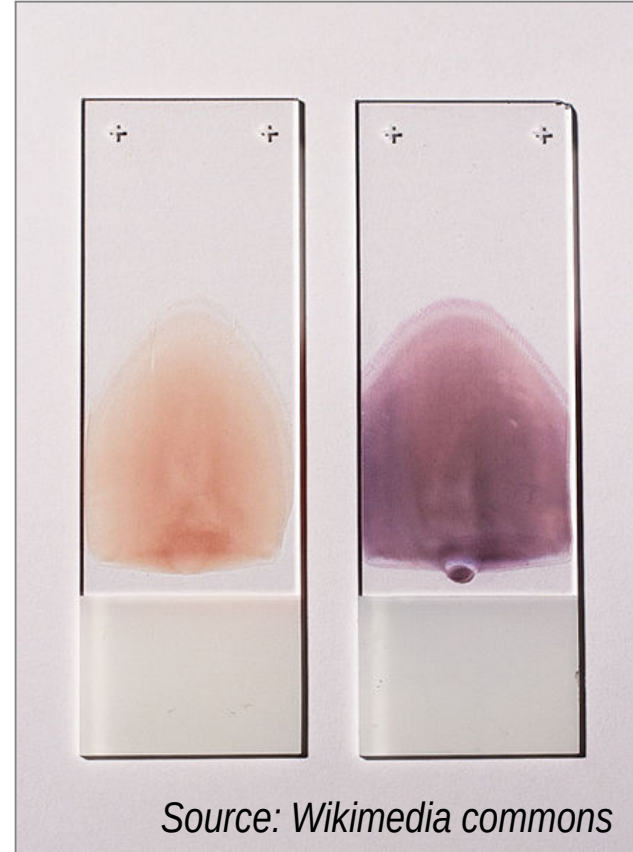

Thin smear: following fixation by methanol,
staining by Giemsa

PERIPHERAL BLOOD: **THICK SMEARS**



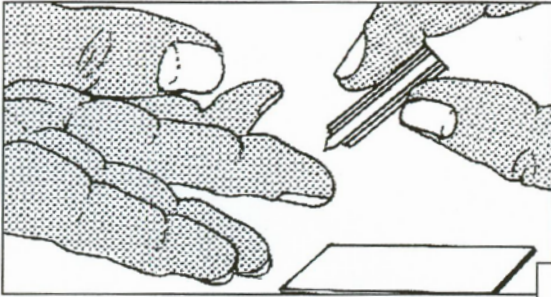

1

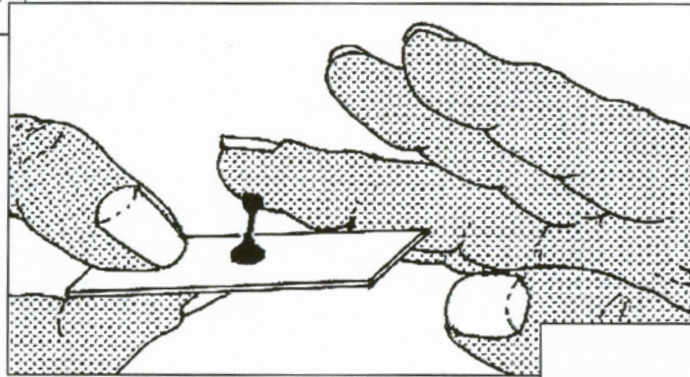

2



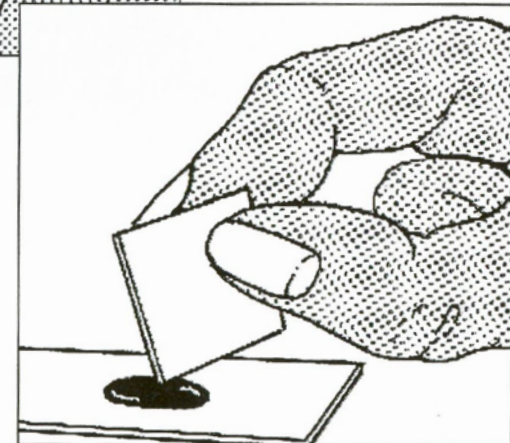

3

PERIPHERAL BLOOD: **THIN SMEARS**



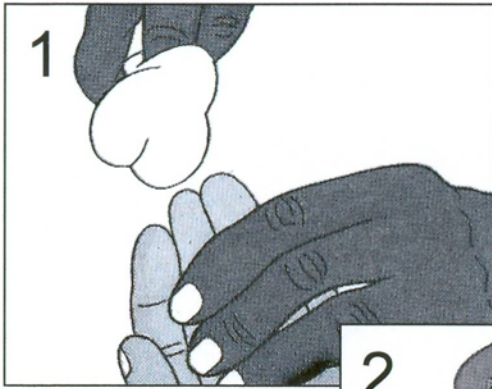

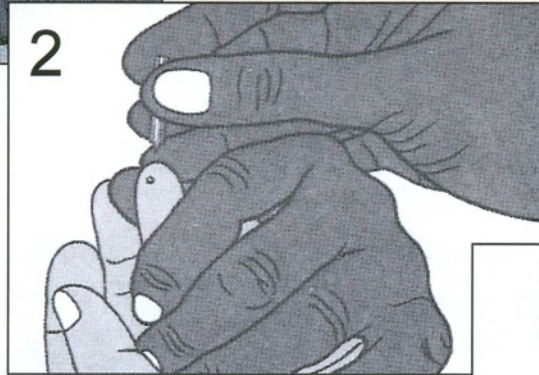

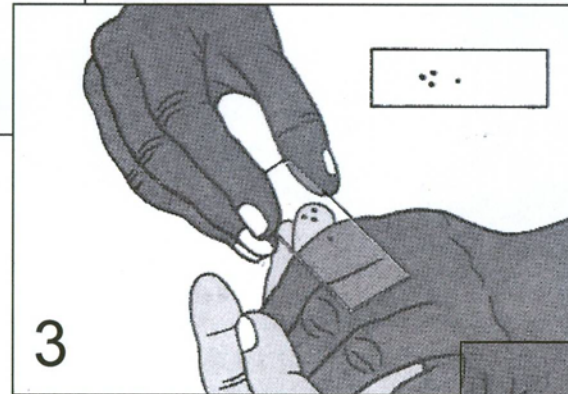

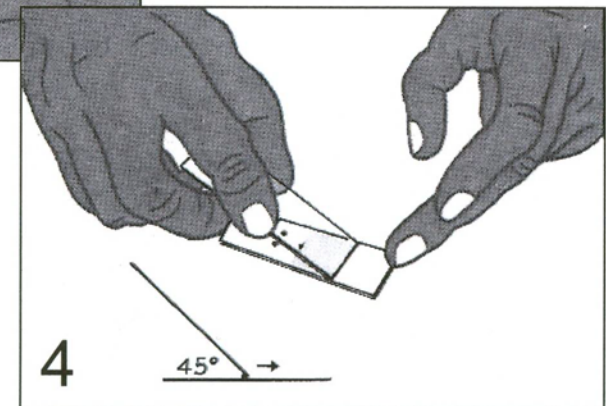

MICROSCOPY

EXAMINATION OF FAECAL SMEARS



smear → fixation → staining

e.g. eggs of intestinal protozoa

MICROSCOPY

EXAMINATION OF FAECAL THICK SMEARS

Kato-Katz Technique – cellophane faecal thick smears

(glycerol-malachite green or glycerol-methylene blue solution; solutions are poured into the cellophane strips and soaked in this solution in a jar)



e.g. eggs of intestinal helminths

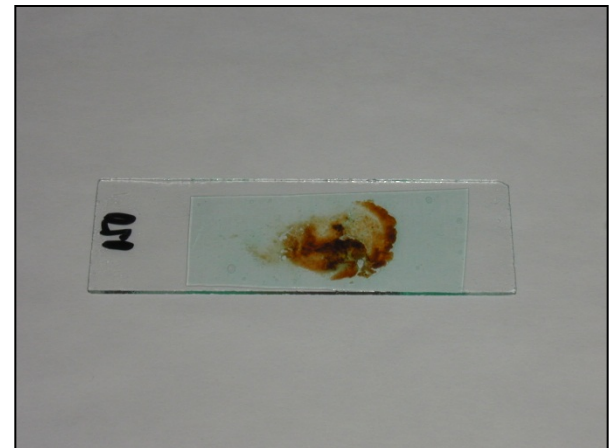

MICROSCOPY

EXAMINATION OF CONCENTRATED MOUNTS

FECAL CONCENTRATION PROCEDURES

various layers seen in the tubes after centrifugation



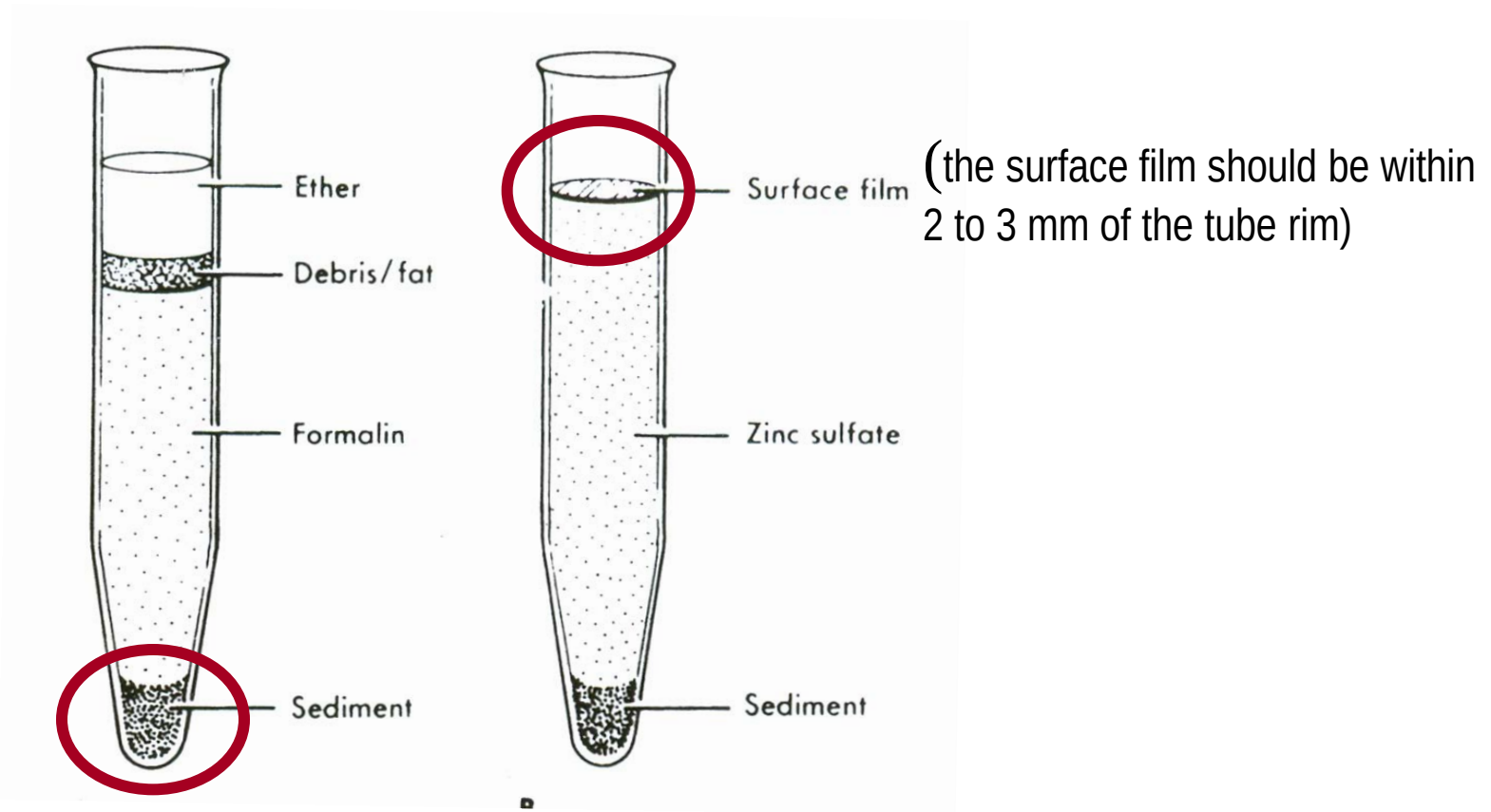

A) Formalin-ether

B) Zinc sulfate

MICROSCOPY

EXAMINATION OF CONCENTRATED MOUNTS

FLOTATION

Zinc Sulfate (33% aqueous solution)



e.g. protozoan cysts, helminthic eggs



DETECTION OF THE AGENT

2) INDIRECT – using specific methods, detection of specific **antibodies in the serum, vitreous humour, CTF**(when the agent is localised in the organ/tissue)

methods: e.g., ELISA, IHA, IFAT, WB
material: condensable blood



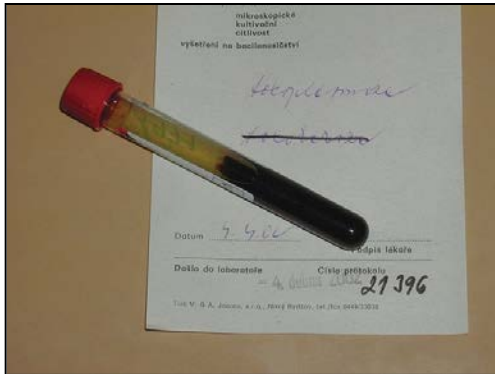

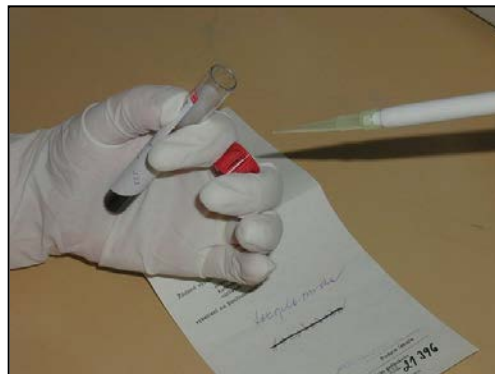

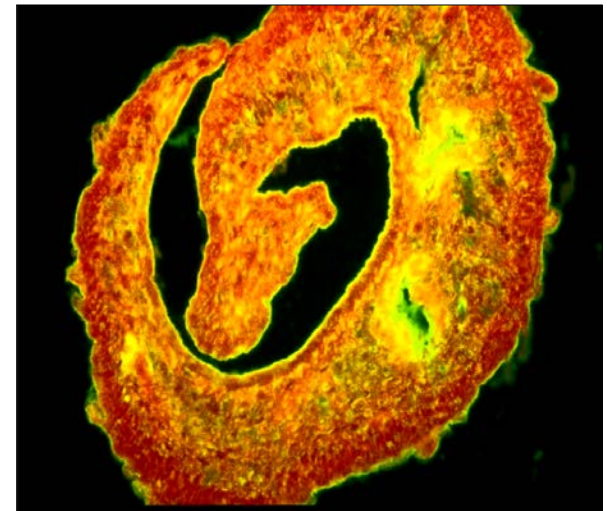

Examples

Trichomonas vaginalis

Trophozoites: vaginal cavity and urethra

Transmission: venereal contacts

Diagnose: **examination of discharge, vaginal smears
(staining mounts, culturing)**



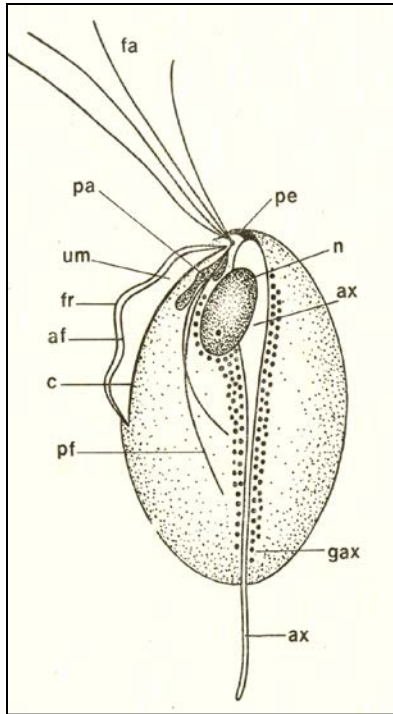

fa: anterior flagella, **fr:** posterior flagella,
n: nucleus, **ax:** axostyle, **um:** undulating
membrane

1) FRESH MOUNTS (culture)



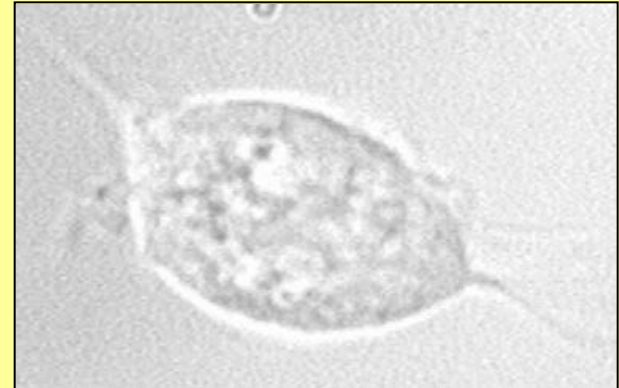

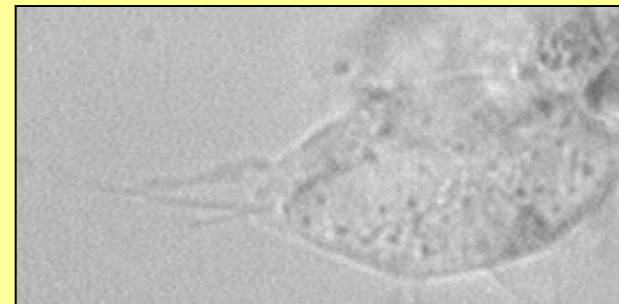

size: 10-30 μm x 6-20 μm

STAINED DRY SMEARS

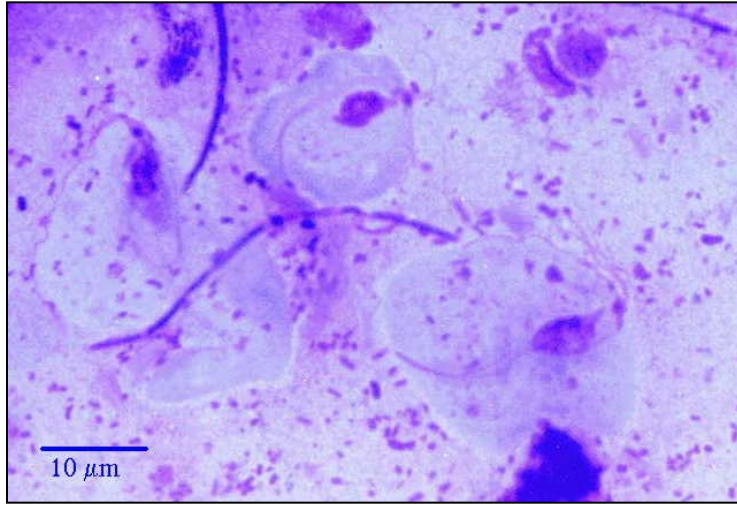

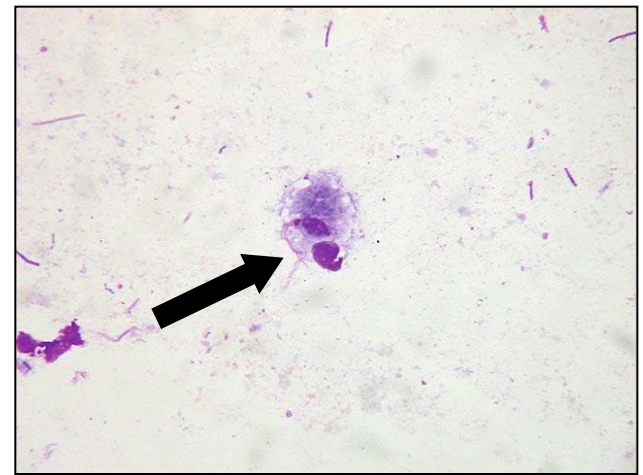

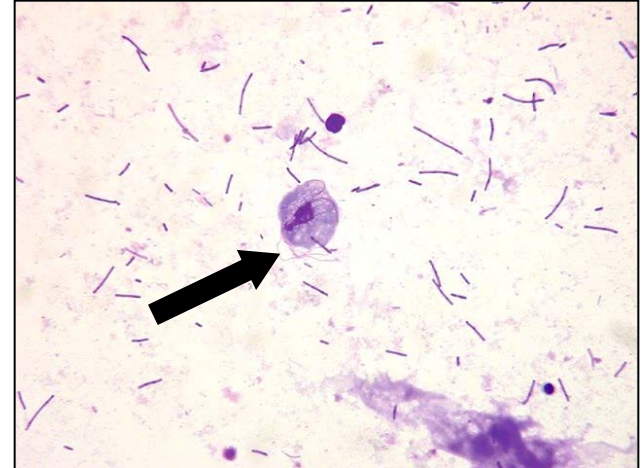

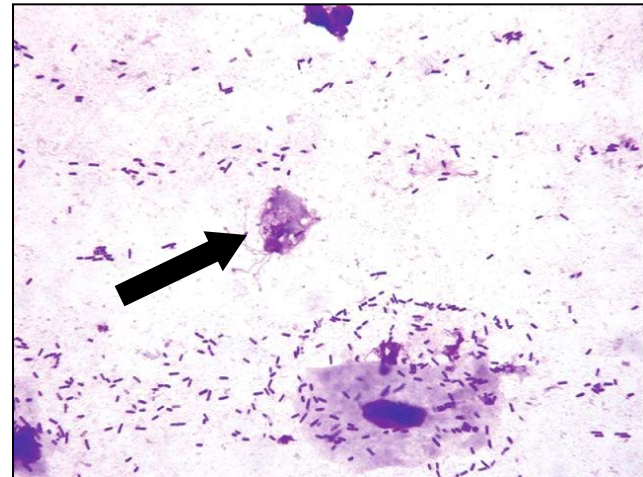

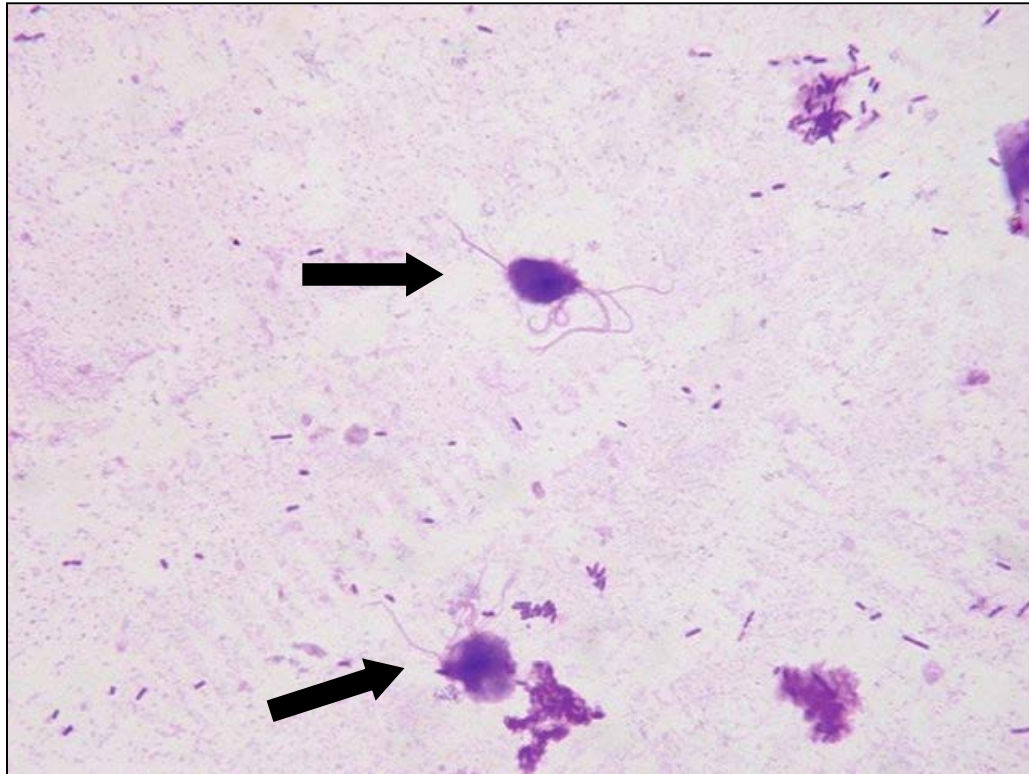

Plasmodium

Disease: malaria

Transmission: vector

Diagnose: examination of peripheral blood smears
and other techniques such as PCR

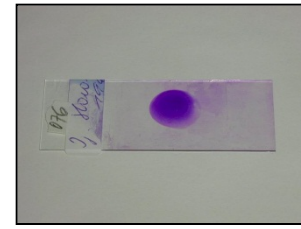

3) STAINED BLOOD SMEARS



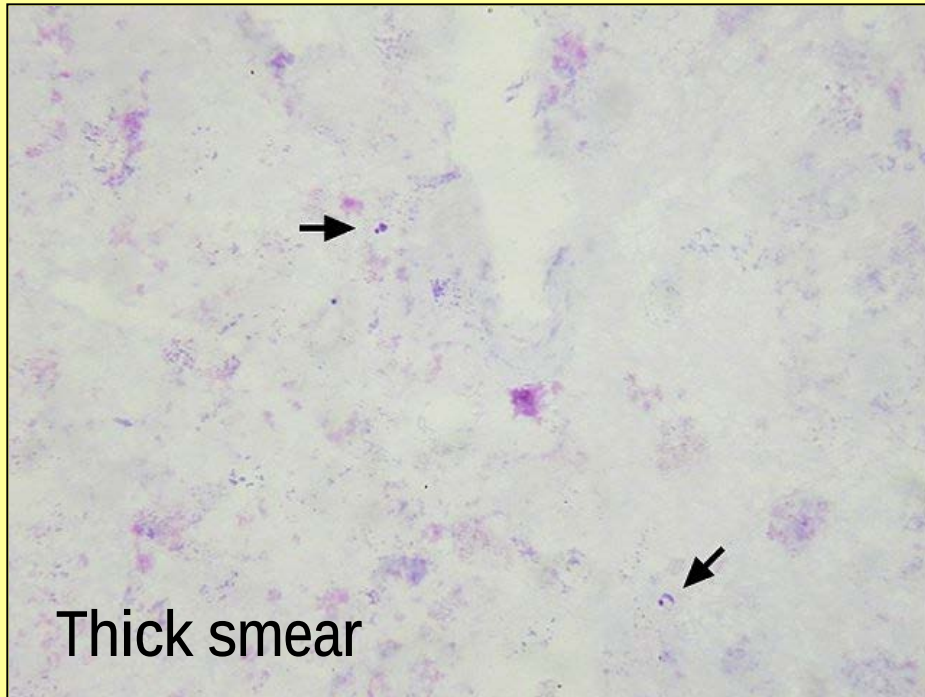

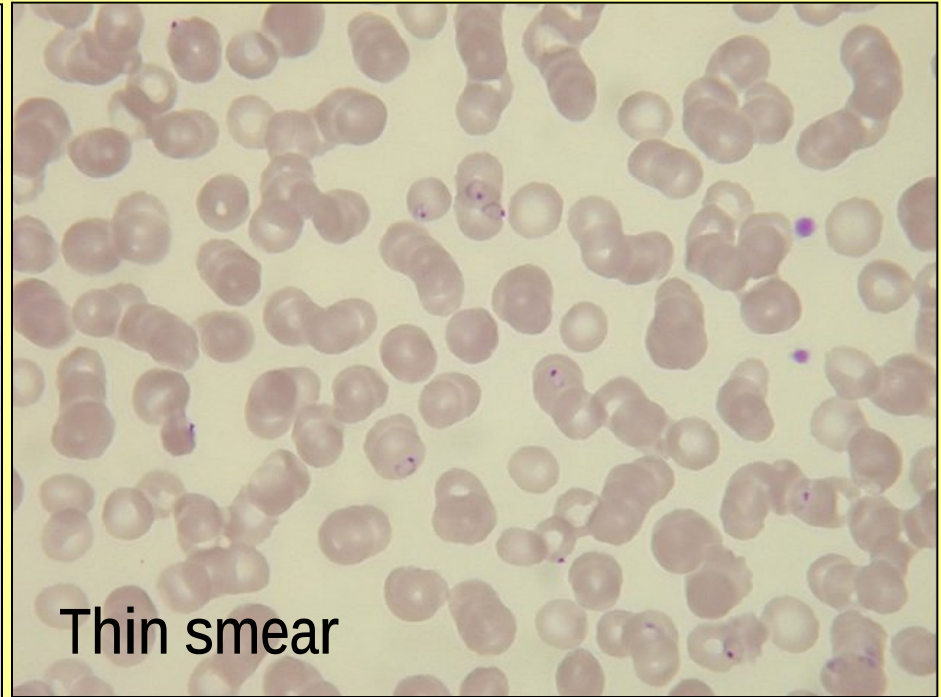

a) *Entamoeba histolytica*

b) *Giardia intestinalis*



Disease: **a),b)** intestinal and **a)** extraintestinal infections
Transmission: per os (food born infection)
Diagnose: intestinal: examination of stool,
extraintestinal: detection of antibodies, imaging

4,5) STAINED FAECAL SMEARS

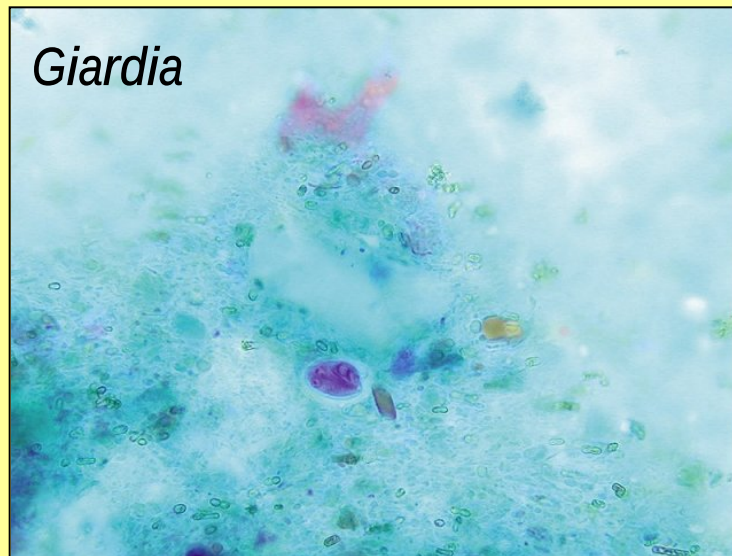

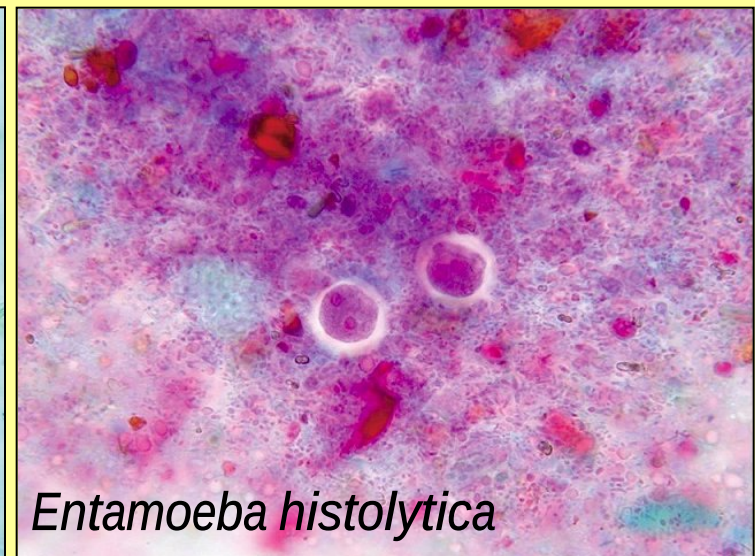

Ascaris lumbricoides

Disease: mainly intestinal infection
Transmission: per os (food born infection)
Diagnose: examination of stool



6) MOUNTS PREPARED BY FLOTATION METHOD

fertile



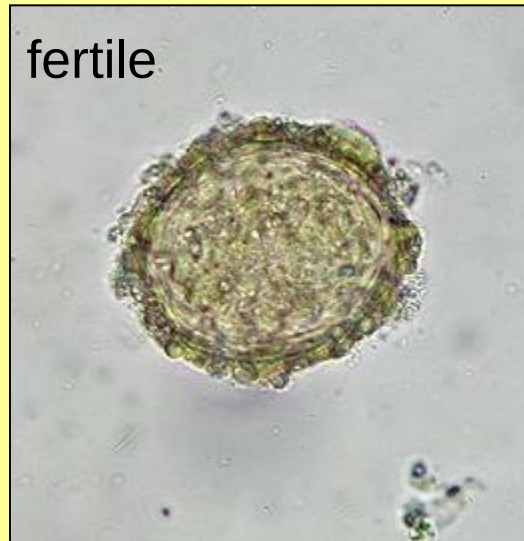

Size: 60 x 45 μm

infertile



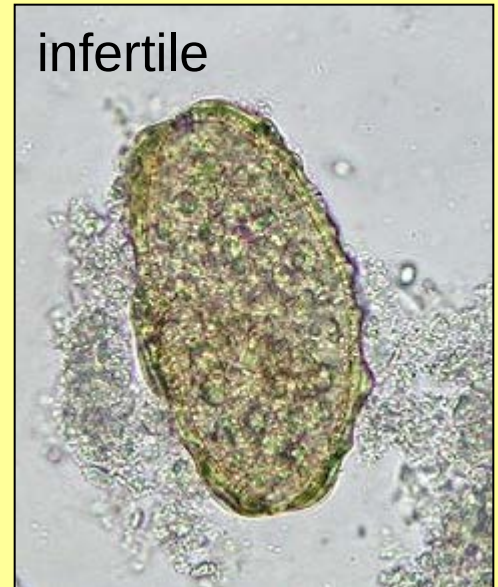

Size: 80 x 45 μm

Schistosoma mansoni

Disease: intestinal and organ infection

Transmission: by cercariae (water-born infection)

Laboratory dg.: **examination of stool, detection of antibodies, imaging**

7) Quantitative compressed biopsy technique



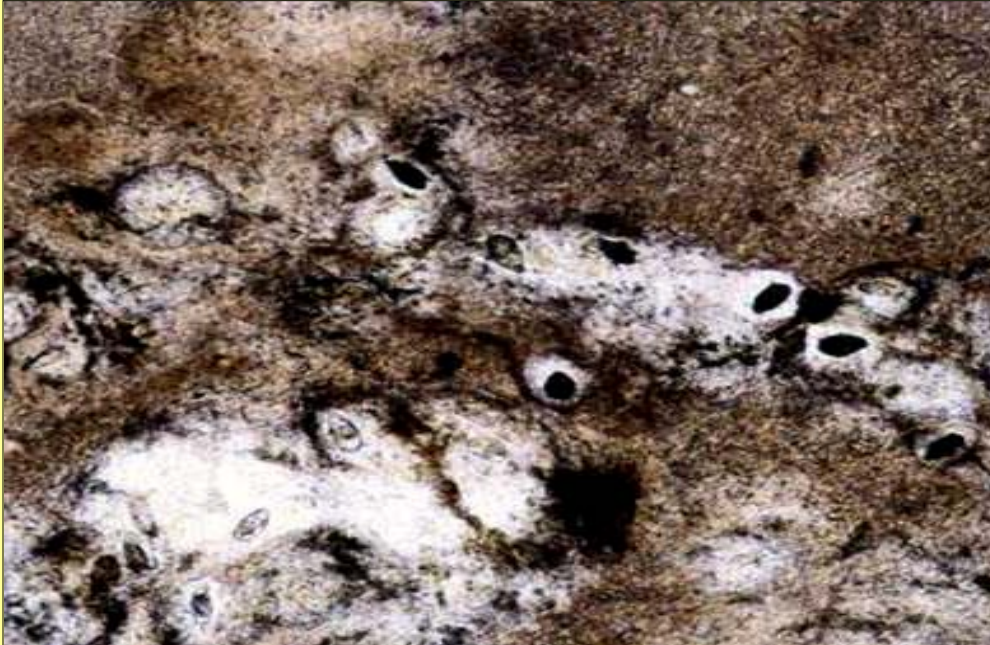

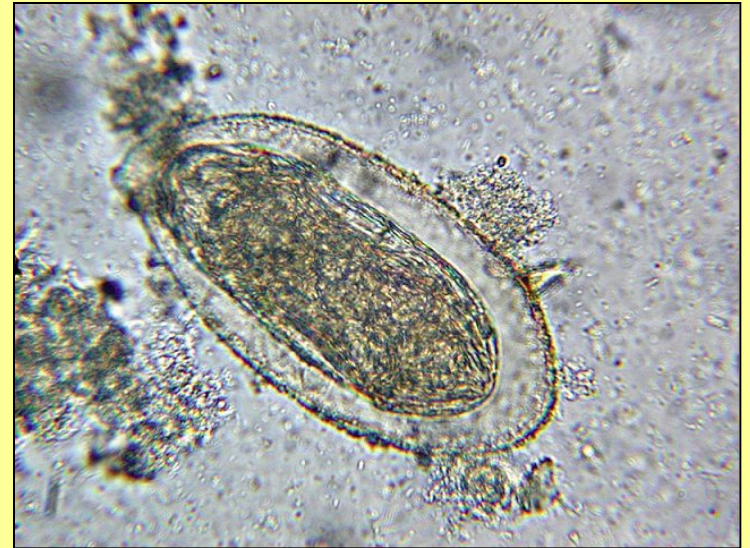

Size: 130-180 x 60-76 μm

Thank you for attention